# The Role of Diffusion-weighted Imaging in Patients with Brain Tumors

Kinuko Kono, Yuichi Inoue, Keiko Nakayama, Miyuki Shakudo, Michiharu Morino, Kenji Ohata, Kenichi Wakasa, and Ryusaku Yamada

BACKGROUND AND PURPOSE: Diffusion-weighted images (DWIs) have been used to study various diseases, particularly since echo-planar techniques shorten examination time. Our hypothesis was that DWIs and tumor apparent diffusion coefficients (ADCs) could provide additional useful information in the diagnosis of patients with brain tumors.

METHODS: Using a 1.5-T MR unit, we examined 56 patients with histologically verified or clinically diagnosed brain tumors (17 gliomas, 21 metastatic tumors, and 18 meningiomas). We determined ADC values and signal intensities on DWIs both in the solid portion of the tumor and in the peritumoral, hyperintense areas on T2-weighted images. We also evaluated the correlation between ADC values and tumor cellularity in both gliomas and meningiomas.

*RESULTS*: The ADCs of low-grade (grade II) astrocytomas were significantly higher (P = .0004) than those of other tumors. Among astrocytic tumors, ADCs were higher in grade II astrocytomas (1.14  $\pm$  0.18) than in glioblastomas (0.82  $\pm$  0.13). ADCs and DWIs were not useful in determining the presence of peritumoral neoplastic cell infiltration. The ADC values correlated with tumor cellularity for both astrocytic tumors (r = -.77) and meningiomas (r = -.67).

CONCLUSION: The ADC may predict the degree of malignancy of astrocytic tumors, although there is some overlap between ADCs of grade II astrocytomas and glioblastomas.

MR diffusion imaging has been used to study various diseases and the normal brain (1-10). The development of techniques capable of accurately depicting tumor grades in vivo is important for determination of the most appropriate treatment for glioma. An unfortunate choice of biopsy site or insufficiently large samples may result in an incorrect histologic diagnosis. In malignant gliomas, peritumoral edema, which can be depicted with either CT or MR imaging, often has been reported to have infiltrating neoplastic cells (11). Therefore, the tumor border is still inaccurately depicted even with imaging techniques. Because our initial observations of astrocytic tumors revealed a relatively good correlation between apparent diffusion coefficient (ADC) and tumor cellularity, we expanded our study to include brain tumors metastasized from elsewhere and meningiomas, both of which commonly have peritumoral edema. Our hypothesis

mor ADCs could provide additional useful information in the diagnosis of patients with brain tumors, such as tumor malignancy, peritumoral infiltration, and the type of meningioma.

was that diffusion-weighted images (DWIs) and tu-

#### Methods

We enrolled 56 patients with histologically verified or clinically diagnosed brain tumors. They ranged in age from 27 to 78 years (mean, 55.5 years). Seventeen gliomas (nine glioblastomas and eight grade II astrocytomas), 21 metastatic tumors, and 18 meningiomas were included. Four patients with glioblastoma underwent surgery, and two underwent biopsy. Two cases of glioblastoma were diagnosed on the basis of CT, MR imaging, and cerebral angiography, which showed abnormal neovascularity and early venous filling; these patients did not undergo surgery. One patient with recurrent low-grade astrocytoma also did not receive surgery. In one patient with glioblastoma and two patients with grade II astrocytoma, the tumors were recurrent. In patients with metastases to the brain, the primary tumors included 13 lung carcinomas, five gastrointestinal carcinomas, two renal cell carcinomas, and one breast cancer. Only three patients with metastatic tumors underwent surgery and histologic diagnosis; all other such patients were diagnosed clinically. There were eight meningothelial, eight fibrous, and two transitional meningiomas. The meningiomas did not show discernible calcification on CT scans (calcified meningiomas were excluded from this study). One meningioma was recurrent. Peritumoral edema (hyperintense area on T2-weighted images) was noted for eight of nine

Received July 11, 2000; accepted after revision December 6. From the Department of Radiology (K.K.), Izumi Municipal Hospital, Izumi-shi and the Departments of Radiology (Y.I., K.N., M.S., R.Y.), Neurosurgery (M.M., K.O.), and Pathology (K.W.), Osaka City University Medical School, Osaka, Japan. Address reprint requests to Kinuko Kono, MD, Department of Radiology, Izumi Osaka City University Medical School, 1-4-3 Asahicho Abeno-ku Osaka-shi 545-8585 Japan.

© American Society of Neuroradiology

1082 KONO AJNR: 22, June/July 2001

Signal intensities on DWI (b = 1000), by type of tumor

	Low-grade			
	Glioblastoma	Astrocytoma	Metastatic tumor	Meningioma
Solid portion of tumor	(n = 9)	(n = 8)	(n = 21)	(n = 18)
Mildly hyperintense	5	2	12	8
Moderately hyperintense	0	3	1	3
Isointense	4	3	8	9
Low	2	0	7	3
Peritumoral edema	(n = 6)	(n = 4)	(n = 19)	(n = 10)
Mildly hyperintense	2	0	7	2
Moderately hyperintense	3	2	1	2
Isointense	3	2	11	6
Low	0	0	0	0

Note.—Some glioblastomas, metastatic tumors, and meningiomas showed mixed intensity, so the total number of signals exceeds the total number of tumors.

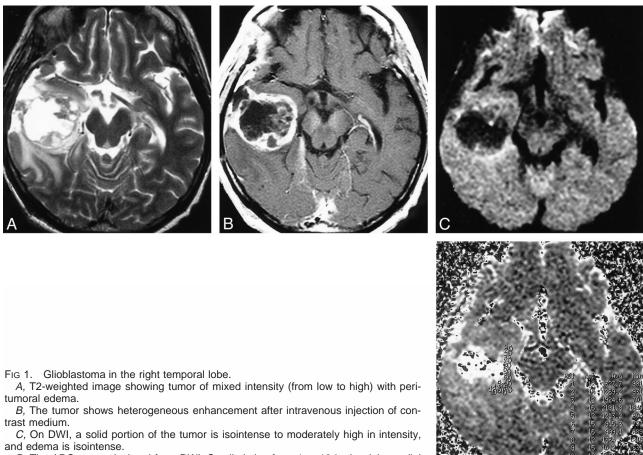

 $\it{D}$ , The ADC map calculated from DWI. Small circles from 1 to 12 in the right medial temporal lobe indicate the regions of interest (which are too small to be seen).

glioblastomas, four of eight grade II astrocytomas, 19 of 21 metastatic tumors, and 10 of 18 meningiomas.

Using a 1.5-T MR unit, we obtained axial T1-weighted images with imaging parameters of 500/14–15 (TR/TE), a slice thickness of 5 mm, an interslice gap of 1.5 mm, a field of view of 20 to 24  $\times$  20 to 24, and a matrix of 256  $\times$  192 to 256; T2-weighted spin-echo images with imaging parameters of 4000/102 to 105 (TR/TE), a slice thickness of 5 mm, an interslice gap of 1.5 mm, a field of view of 20 to 24  $\times$  20 to 24, and a matrix of 256  $\times$  224 to 256; and DWIs with imaging param-

eters of 5000/101 to 118 (TR/TE), a slice thickness of 5 mm, an interslice gap of 1.5 mm, a field of view of 20 to  $24 \times 20$  to 24, a matrix of  $128 \times 128$ , bandwidth of 79 kHz, gradient strength of 22 mT, duration of diffusion gradients of 31 ms, and gradient separation of 42 ms, in three orthogonal directions. The DWIs were acquired (b values = 0, 600, 800, 1000) by using the echo-planar imaging (EPI) sequence that combined the motion-probing gradient (MPG) before and after the  $180^{\rm o}$  pulse with EPI readout, and fat was suppressed by placing a frequency-selective RF pulse before the pulse sequence.

AJNR: 22, June/July 2001 BRAIN TUMOR 1083

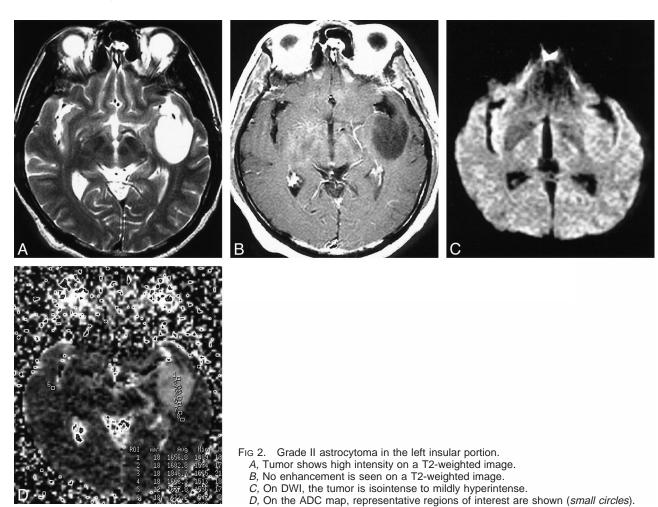

We then obtained contrast-enhanced, axial T1-weighted images from each patient. The ADC maps and values were calculated on a workstation. We recorded the ADC values from the solid portion of the tumor and from peritumoral, hyperintense areas on T2-weighted images. The ADC values in our study represent averaged ADCs of two to five regions of interest (ROIs); each ROI was about 10 to 20 mm² (Figs 1–5). We also recorded signal intensities on DWIs of the tumor and of the peritumoral, hyperintense areas on T2-weighted images for possible contribution to tumor grading and quantification of neoplastic cell infiltration. Because subtle hyperintensity is a common, nonspecific finding, we classified these intensities into two grades: mild or moderate. In patients who had grade II astrocytoma with poor enhancement, ROIs were chosen after identifying the tumor area on T1- and T2-weighted images.

Surgical specimens were reviewed by a pathologist. In this article, we use the terms glioblastoma and malignant glioma interchangeably. Tumor specimens were graded according to criteria from the World Health Organization (12). Tumor cellularity was analyzed in four patients with glioblastoma and six patients with grade II astrocytoma (all six cases were grade II), eight patients with meningothelial meningiomas, and eight patients with fibrous meningiomas. Tumor cellularity could not be determined for five of nine patients with glioblastoma; two did not undergo surgery and three had histologic specimens insufficient for cell counting. Two of eight patients with grade II astrocytoma were not analyzed for tumor cellularity for similar reasons. Only three histologic specimens of metastatic tumor were obtained.

Tumor cellularity was calculated with a computer program that used the following algorithm. First, digitized sample images

were cut out from original microscopic histologic images containing an ROI; these had a  $512 \times 512$  display matrix and 8-bit gray level. We then derived binary image data from the sample images using a threshold value estimated from histogram analysis of the sample images. Finally, we calculated cellularity between the area of tumor cells separated by the binary procedure and the whole area of sample images. The accuracy of this application was confirmed by prestudy examination of simulated sample images for which cellularity was already known. Statistical analysis was performed with Student's t test.

## Results

ADCs of Tumor and Peritumoral, Hyperintense Areas on T2-weighted Images

The ADCs of the tumors are shown in Figure 6. They ranged from 0.65 to  $1.06 \times 10^{-3}$  mm²/s (mean  $0.82 \pm 0.13 \ 10^{-3}$  mm²/s) in nine patients with glioblastoma, from 0.88 to  $1.41 \times 10^{-3}$  mm²/s ( $1.14 \pm 0.18 \times 10^{-3}$  mm²/s) in eight patients with grade II astrocytoma, from 0.35 to  $1.37 \ (0.79 \pm 0.23 \times 10^{-3}$  mm²/s) in 21 patients with metastatic tumor, and from 0.51 to  $1.08 \ (0.78 \pm 0.17 \times 10^{-3}$  mm²/s) in 18 patients with meningioma. Among patients with astrocytic tumors, those with glioblastoma had lower ADC values than those

1084 KONO AJNR: 22, June/July 2001

Fig 3. Tumor in the right occipital lobe, metastasized from the lung.

A, On a T2-weighted image, the solid portion of the tumor is mildly hyperintense, and peritumoral edema is present anterior to the tumor.

B, Tumor shows relatively homogeneous enhancement after injection of contrast medium.

*C*, On DWI, the solid portion of the tumor is isointense to mildly high in intensity.

D, Regions of interest are shown (*small circles*) on the ADC map. The ADC values are 0.80, 0.74, 0.68, and 0.67, and the averaged ADC value is 0.72. Apparent restricted diffusion (high signal) in the tumor periphery appears to reflect T2 shine-through effect, although peripheral high intensity is not seen on the T2-weighted image.

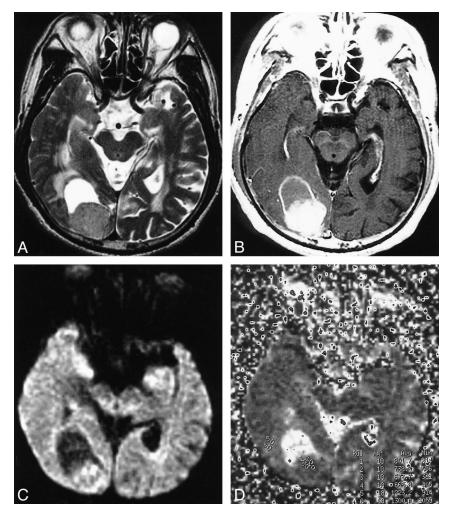

with grade II astrocytoma (P=.0008). The ADC did not differ significantly between patients with glioblastomas versus metastatic tumors. Patients with meningiomas had a wide range of ADCs: from 0.51 to  $1.11 \times 10^{-3}$  mm²/s ( $0.80 \pm 0.22 \times 10^{-3}$  mm²/s) in eight patients with meningothelial meningioma, and 0.62 to  $0.88 \times 10^{-3}$  mm²/s ( $0.74 \pm 0.08 \times 10^{-3}$  mm²/s) in eight patients with fibrous meningioma, to  $0.66 \times 10^{-3}$  mm²/s and  $1.04 \times 10^{-3}$  mm²/s in 2 patients with transitional meningioma. For patients with meningioma, tumor histology (meningothelial meningioma, fibrous meningioma or transitional meningioma) did not correlate significantly with ADCs (Fig 7).

The ADCs in peritumoral, hyperintense areas on T2-weighted images ranged from 1.06 to 2.09  $\times$   $10^{-3}$  mm²/s (1.42  $\pm$  0.32  $\times$   $10^{-3}$  mm²/s) in eight patients with glioblastoma, from 1.28 to 1.45  $\times$   $10^{-3}$  mm²/s (1.38  $\pm$  0.07  $\times$   $10^{-3}$  mm²/s) in four patients with grade II astrocytoma, from 0.87 to 2.61  $\times$   $10^{-3}$  mm²/s (1.37  $\pm$  0.41  $\times$   $10^{-3}$  mm²/s) in 19 patients with metastatic tumor, and from 1.05 to 1.88  $\times$   $10^{-3}$  mm²/s (1.36  $\pm$  0.24) in 10 patients with meningioma. The ADC values for peritumoral edema did not differ significantly among patients

with glioblastoma, grade II astrocytoma, metastatic tumor, or meningioma.

## Signal Intensities of Tumor and Peritumoral Edema

Signal intensities on DWIs (b=1000) of tumor and peritumoral edema are shown in the Table. The signal intensities of tumor varied within each tumor group, and no significant difference was found in them among patients with glioblastoma (Fig 1), grade II astrocytoma (Fig 2), metastatic tumor (Fig 3), or meningioma (Figs 4 and 5). The signal intensity of peritumoral edema ranged from isointense to mildly or moderately hyperintense within each group, and no significant differences were noted among the groups.

#### Tumor Cellularity and Its Correlation with ADC

For astrocytic tumors, tumor cellularity ranged from 8.2-34.7% in patients with glioblastoma and was <15% in those with grade II astrocytoma. Tumor cellularity correlated relatively well with ADC for astrocytic tumors (r = -.77 [Fig 8]). Among

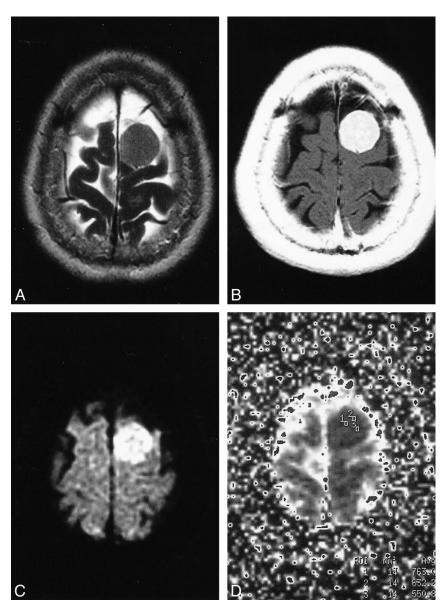

Fig 4. Meningothelial meningioma in the left high frontal convexity.

1085

- A, On a T2-weighted image, tumor is mildly high in intensity.
- B, Tumor enhances homogeneously on a T2-weighted image.
  - C, The tumor is of high intensity on DWI.
- D, Regions of interest are shown on the ADC map. The ADC values are 0.76, 0.63, and 0.55, and the averaged ADC value is 0.65. Restricted diffusion in the tumor probably is caused by high tumor cellularity.

patients with meningioma, tumor cellularity ranged from 2.3–25.9% in those with meningothelial meningioma and from 5.1–17.5% in those with fibrous meningioma and exhibited a relatively good correlation with ADC (r = -.67) (Fig 9), although not as good as for astrocytic tumor. Tumor cellularity of patients with metastases to the brain ranged from 15–27.1%. Because we had only three histologic specimens of metastases, insufficient for statistical analysis, we did not determine the correlation of ADC with tumor cellularity in these patients.

## Discussion

MR diffusion imaging has been used to study water mobility in normal brain tissue (1, 2), cerebral infarction (2), multiple sclerosis (3), gliomas (4–8), and brain abscesses (8, 9) and to differentiate between arachnoid cysts and epidermoid cysts (10) and other diseases (7, 8, 13, 14). Gliomas are

the most common brain tumors. On imaging studies, malignant gliomas usually are enhanced after intravenous contrast injection and show peritumoral edema, whereas, except for pilocytic astrocytoma and giant-cell astrocytoma, low-grade gliomas usually show little to no abnormal enhancement or peritumoral edema. Differentiation of these two types of tumors occasionally may be difficult, because low-grade astrocytomas also may show abnormal contrast enhancement and peritumoral edema. In fact, abnormal enhancement was noted in four of eight patients with grade II astrocytoma in our study, and peritumoral edema was found in four patients.

We found that ADC values cannot be used in individual cases to differentiate tumor types reliably. Although the ADCs of grade II astrocytoma and glioblastoma overlapped somewhat, the combination of routine image interpretation and ADC had a higher predictive value. Our results indicate

Fig 5. Fibrous meningioma in the left convexity.

A, On a T2-weighted image, tumor intensity is mildly high and edema is present anterior to the tumor.

B, The tumor enhances homogeneously.

C, On DWI, the peripheral portion of the tumor is moderately hyperintense and the central portion is isointense. Peritumoral edema is mildly high in intensity.

D, Regions of interest are shown on the ADC map. The ADC values are 0.83, 0.74, 0.71, 0.67, and 0.57, and the averaged ADC value is 0.70. Some areas of apparent restricted diffusion in the tumor probably reflect T2 shine-through effect, because ADC values in these areas are not low and the signals in those areas show high intensity on the T2-weighted image.

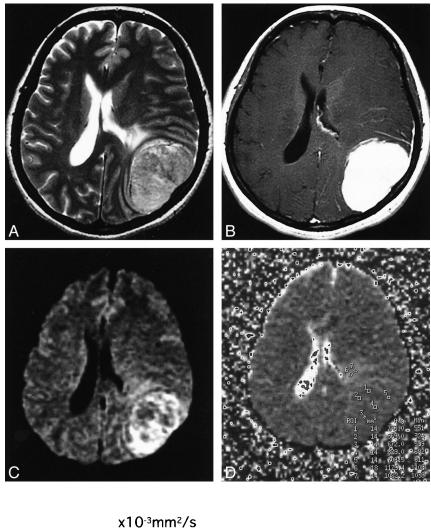

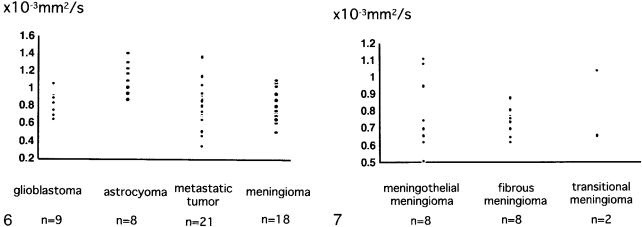

Fig 6. The ADCs of tumor for glioblastomas, grade II astrocytomas, metastatic tumors, and meningiomas. The ADCs of astrocytomas are higher than those of other tumors, while ADCs of glioblastomas are lower than those of grade II astrocytomas.

Fig 7. The ADCs of each histologic type of meningioma. No significant difference is present among histologic types.

that lower ADCs suggest malignant glioma, whereas higher ADCs suggest low-grade astrocytoma. These results agree with those of previous reports (8). Although no patients with anaplastic astrocytoma were included in our study, we expect that the ADCs of this type of tumor (a grade III astrocytoma) will be intermediate between those of glio-

blastoma and grade II astrocytoma. The ADC was not useful for differentiating one type of meningioma from another (Figs 4 and 5).

It would be of interest to determine which components of tumor histology contribute to the differences in ADCs, ie, tumor cellularity, tumor matrices, fibrous or gliotic tissues, or all of these.

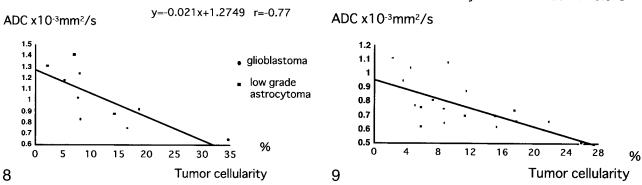

Fig. 8. A correlation (r = -.77) is observed between tumor cellularity and ADC values of astrocytic tumors.

Fig 9. A correlation (r = -.67) is observed between tumor cellularity and ADC values of meningiomas.

Among these, tumor cellularity is an important factor in determining tumor malignancy and can be analyzed objectively by specially designed software. The coefficient of correlation between tumor cellularity and ADC was -.77 for astrocytic tumors. Our observations are consistent with a previous study of tumor cellularity and grading of gliomas (5). In a similar manner, cellularity was analyzed in noncalcified meningiomas and exhibited a relatively good correlation with ADC, with a coefficient of -.67. We therefore believe that tumor cellularity is a major determinant of ADC values of brain tumors, although probably not the only one.

Malignant gliomas have neoplastic cells in the peritumoral edema (peritumoral, hyperintense areas on T2-weighted images; peritumoral, low-density areas on CT; or both). We hypothesized that DWIs or ADC values could delineate areas of neoplastic cell infiltration. Indeed, Tien et al (6) could distinguish areas of peritumoral, neoplastic cell infiltration from predominantly peritumoral edema when abnormalities were located in the white matter aligned in the direction of the diffusion-weighted gradient. Our findings do not support the hypothesis that peritumoral neoplastic cell infiltration can be depicted by ADCs or ADC maps, however. A drawback of our study is that biopsy of peritumoral edematous areas was not performed for histologic examination at surgery.

We also analyzed tumor cellularity, intensities on T2-weighted images, and ADCs of patients with meningioma. As noted above, tumor cellularity correlated relatively well with ADC, but no significant relationship was found between tumor ADC and histologic classification for meningioma.

## Conclusion

In conclusion, ADC values cannot be used in individual cases to differentiate tumor types reliably. Although the ADCs of patients with grade II astrocytoma and glioblastoma overlapped somewhat, the combination of routine image interpretation and ADC had a higher predictive value. Our

results do not support the hypothesis that DWIs or ADCs can distinguish neoplastic cell infiltration in peritumoral edema in patients with malignant glioma. The ADCs of glioma and meningioma are related to tumor cellularity. We believe that DWIs and ADCs can provide information useful to diagnose brain tumors that cannot be obtained with conventional MR imaging.

## Acknowledgments

We acknowledge the support of Junji Shiraishi, Masako N. Hosono, Haruyuki Fukuda, and Naohiro Tsuyuguchi.

#### References

- Chenevert TL, Brunberg JA, Pipe JG. Anisotropic diffusion in human white matter: demonstration with MR techniques in vivo. Radiology 1990;177:401–405
- Chien D, Buxton BR, Kwong KK, Brady JT, Rosen RB. MR Diffusion imaging of the human brain. J Comput Assist Tomogr 1990:14:514–520
- Larsson HBW, Thomsen C, Frederiksen J, Stubgaard M, Henriksen O. In vivo magnetic resonance diffusion measurement in the brain of patients with multiple sclerosis. Magn Reson Imaging 1993;10:712
- Brunberg JA, Chenevert TL, McKeever PE, et al. In vivo MR determination of water diffusion coefficients and diffusion anisotropy: correlation with structural alteration in gliomas of the cerebral hemispheres. AJNR Am J Neuroradiol 1995;16: 361-371
- Sugahara T, Korogi Y, Kochi M, et al. Usefulness of diffusionweighted MRI with echo-planar technique in the evaluation of cellularity in gliomas. J Magn Reson Imaging 1999;9:53–60
- Tien RD, Felsberg GJ, Friedman H, Brown M, MacFall J. MR imaging of high-grade cerebral gliomas: value of diffusionweighted echo planar pulse sequences. Am J Radiol 1994;162: 671–677
- Krabbe K, Gideon P, Wagn P, Hansen U, Thomsen C, Madsen F. MR diffusion imaging of human intracranial tumours. Neuroradiology 1997;39:483–489
- Noguchi K, Watanabe N, Nagayoshi T, et al. Role of diffusionweighted echo-planar MRI in distinguishing between brain abscess and tumour: a preliminary report. Neuroradiology 1999; 41:171–174
- Ebisu T, Naruse S, Horikawa Y, et al. Discrimination between different types of white matter edema with diffusion-weighted MR imaging. J Magn Reson Imaging 1993;3:863–868
- Tsuruda SJ, Chew MW, Moseley EM, Norman D. Diffusionweighted MR imaging of the brain: value of differentiating between extra axial cysts and epidermoid tumors. AJNR Am J Neuroradiol 1990;11:925–931
- 11. Kelly PJ, Daumas-Duport C, Kispert DB, Kall BA, Scheithauer BW, Illig JJ. Imaging-based stereotaxic serial biopsies in un-

KONO AJNR: 22, June/July 2001

**treated intracranial glial neoplasms.** *J Neurosurg* 1987;66: 865–874

 Kleihues P, Burger PC, Scheithauer BW, Sobin LH. Histological Typing of Tumors of the Central Nervous System; World Health Organization International Histological Classification of Tumors 2nd ed. New York: Springer-Verlag; 1992:1–40

1088

- Tsuchiya K, Katase S, Yoshino A, Hachiya J. Diffusion-weighted MR imaging of encephalitis. Am J Radiol 1999;173: 1097–1099
- 14. Na DL, Suh CK, Choi SH, Moon HS, et al. Diffusion-weighted magnetic resonance imaging in probable Creutzfeldt-Jakob disease. Arch Neurol 1999;56:951–957