Journal of Computer Assisted Tomography: <u>March/April 1997 - Volume 21 - Issue 2 - pp 171-174</u> Neuroradiology

# Magnetization Transfer Imaging of the Pituitary: Further Insights into the Nature of the Posterior "Bright Spot"

### Holder, Chad A.; Elster, Allen D.

### **Author Information**

From the Department of Radiology, Bowman Gray School of Medicine, Wake Forest University, Medical Center Boulevard, Winston-Salem, NC 27157-1022, U.S.A.

Address correspondence and reprint requests to Dr. A. D. Elster.

## Abstract

Purpose: After more than a decade of investigation, the chemical nature of the posterior pituitary "bright spot" remains elusive. Speculations into the source of this high signal have included relaxation of water by phospholipid vesicles, vasopressin, paramagnetic substances, and membrane-associated proteins. We hypothesized that if the T1 shortening observed in this structure were caused by water/macromolecular interactions, this interaction could be modulated by the use of magnetization transfer (MT) saturation.

<u>Method:</u> Twenty-five normal subjects were recruited over a 2 month period who were identified on routine T1 sagittal head images to have pituitary bright spots with cross-sectional area of >2 mm<sup>2</sup>. Thin section (4 mm), T1-weighted (SE 450/20) sagittal MR images were obtained both with and without the use of an MT suppression pulse (1,000 Hz offset, 200 Hz bandwidth, peak amplitude 7.3  $\mu$ T). Region-of-interest measurements were made of the posterior pituitary lobe, anterior pituitary lobe, genu of corpus callosum, and pons, with MT ratios (MTRs) calculated for each structure.

**Results:** Relatively low (and similar) MTRs were observed in both parts of the pituitary gland: anterior lobe, 12.3%; posterior lobe 10.8%. Paired *t* test analysis demonstrated no statistically significant difference between the MTRs of the anterior and posterior pituitary lobes (p = 0.23). Considerable suppression of signal was noted in the genu (MTR = 25.0%) and pons (MTR = 21.9%). The MTRs of both portions of the pituitary differed significantly from those of the genu and pons (p < 0.00001).

Conclusion: The high signal of the posterior pituitary gland suppresses only slightly on MT images, having a behavior similar to that in the anterior lobe but significantly different

from the rest of the brain. These findings suggest that direct water/macromolecule, water/membrane, or water/phospholipid interactions are not likely to be responsible for the appearance of the bright spot. The experimental results are more consistent with water interacting with a paramagnetic substance or low molecular weight molecule (e.g., vasopressin, neurophysins).

Few issues have excited as much interest or controversy in the recent neuroradiology literature as those surrounding the nature of the pituitary "bright spot" <sup>(1)</sup>. This high signal region in the posterior portion of the sella was easily seen even on early-generation MR scanners and was originally thought to arise from an intrasellar fat pad <sup>(2)</sup>. A number of subsequent investigations showed that the signal did not arise from extrapituitary fat, but rather from water protons within the neurohypophysis <sup>(3-7)</sup>. Furthermore, the presence and size of the bright spot are related to the gland's functional state <sup>(6-9)</sup>. Specifically, the bright spot disappears in diabetes insipidus, and its size can be modulated pharmacologically or by manipulation of serum osmolality. Although the anatomic locus of the bright spot is now firmly established, the substance(s) responsible for T1 shortening is not. Candidates have included antidiuretic hormone (ADH), phospholipid vesicles, and neurophysins <sup>(7.9)</sup>.

To further elucidate the chemical nature of the pituitary bright spot, we set out to study this structure in a group of normal subjects using magnetization transfer (MT) saturation pulses. MT techniques employing high power, off-resonance saturation probe water/macromolecular interactions and help differentiate molecular mechanisms responsible for MR image contrast (10-14).

#### SUBJECTS AND METHODS

Twenty-five normal patients and volunteers were recruited over a 2 month period who were identified on routine T1 sagittal head images to have pituitary bright spots with cross-sectional area of >2 mm<sup>2</sup>. The subjects were 11 females and 14 males, ranging in age from 5 months to 54 years (mean age 21.6 years). Thin section (4 mm), T1-weighted (SE 450/20) sagittal MR images were obtained both with and without the use of an MT suppression pulse. Other imaging parameters included field of view 20 cm, interslice gap 1 mm, image acquisition matrix 192 × 256, receiver bandwidth 16 kHz, and one excitation.

The MT sequence employed was implemented in research mode on a clinical 1.5 T Signa unit (GE Medical Systems, Milwaukee, WI, U.S.A.) operating in research mode. The MT pulse was produced by modifying in software the standard chemical shift selective saturation pulse available on this system <sup>(15)</sup>. Our resultant MT saturation pulse had a bandwidth of 250 Hz and an envelope composed of a 16 ms, apodized sinc function with two side lobes. The frequency offset of this pulse was set at 1,000 Hz downfield from the water resonance. The pulse amplitude was maximized to produce a peak radiofrequency field flux density ( $B_1$ ) of 7.3 µT. After each MT pulse, gradient homospoiling was performed by turning on the *y*-axis (phase-encoding) gradient to maximum amplitude for  $\approx 5$  ms. Allowing for gradient ramp times, the interval between the end of the MT pulse and the beginning of the 90° pulse was  $\approx 6$  ms.

Region-of-interest measurements were made of the posterior pituitary lobe, anterior pituitary

lobe, genu of corpus callosum, and pons, with MT ratios (MTRs) calculated for each structure. The MTR is a convenient index to quantify the degree of signal suppression experienced by a given tissue during an MT experiment. This ratio is calculated by the <u>formula</u> where SI<sub>0</sub> is the signal intensity of the tissue before the MT pulse and SI<sub>m</sub> is the signal intensity after the MT pulse has been applied. The MTR indicates the percentage of signal loss occurring during the irradiation of the immobile pool of protons and consequently is proportional to Forsén and Hoffman's pseudo-first-order rate constant for saturation transfer between two chemical species  $\frac{(16)}{}$ .

 $MTR = (SI_0 - SI_m)/SI_0 \times 100\%$ Equation 1A

#### RESULTS

Relatively low (and similar) MTRs were observed in both parts of the pituitary gland: anterior lobe, 12.3%; posterior lobe, 10.8%. Paired *t* test analysis demonstrated no statistically significant difference between the MTRs of the anterior and posterior pituitary lobes (p = 0.23). Considerable suppression of signal was noted in the genu (MTR = 25.0%) and pons (MTR = 21.9%.) The MTRs of both portions of the pituitary differed significantly from those of the genu and pons (p < 0.00001). This visually apparent result is shown in Fig. 1.

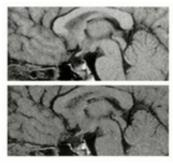

Fig. 1

#### DISCUSSION

Few subjects have elicited as much interest or controversy in the recent radiologic literature as the pituitary "bright spot." This high signal region in the posterior sella was originally misidentified as a sellar "fat pad" <sup>(2)</sup>. Shortly thereafter, Fujisawa et al. provided evidence from T2-weighted images and chemical shift experiments that the signal from the bright spot did not arise in fat, but from water protons in the neural lobe <sup>(3,4,6,8)</sup>. These conclusions were initially met with great skepticism, however, since no direct MR/anatomic correlations were provided and the results directly contradicted the prevailing sellar fat pad theory <sup>(17)</sup>. By 1987, however, the evidence had become inescapable that the bright spot did indeed correspond to the neural lobe <sup>(3,-7)</sup> and was also related to its functional state <sup>(6-9)</sup>. Specifically, the bright spot was noted to disappear in patients with diabetes insipidus <sup>(8,9)</sup>, and its size could be modulated pharmacologically <sup>(5)</sup> and by manipulation of serum osmolality <sup>(6)</sup>.

Although the anatomic locus of the bright spot is now firmly established, the substance(s)

responsible for T1 shortening is not. The signal does not originate from lipid protons (17), although facilitated relaxation of water protons by aliphatic substances remains a possible mechanism. An appealing hypothesis is that granules of ADH are responsible for the short T1 values, but simple solutions of ADH apparently do not possess the appropriate relaxation characteristics (7). Kucharczyk et al. (7) demonstrated that suspensions of phospholipid vesicles similar to those found in the neurohypophysis do have short enough T1 relaxation times; some question remains, however, concerning whether their T2 values are too long (18). The ADH carrier proteins known as neurophysins have also been postulated to be potential enhancers of T1 relaxation, but their role in making the bright spot "bright" remains entirely speculative at present (19).

MT imaging is a relatively new MR technique in which image contrast is modulated by selectively saturating a pool of tightly coupled protons in macromolecules and their associated "bound" water (10-15). Although many variations of this method exist (20), the usual MT technique consists of applying a presaturation pulse with center frequency shifted from the water resonance by several hundred to several thousand Hertz. This off-resonance pulse has sufficient power to saturate protons in the macromolecular pool without directly affecting those in free water. After the MT saturation pulse has been applied, a routine MRI sequence (e.g., SE, GRE) can then be performed. MT saturation of the pool of macromolecular protons is transferred to nearby water molecules, presumably by means of dipolar crosscoupling and chemical exchange interactions (21). Through these complex interactions, tissue relaxation parameters are altered and new image contrasts may be revealed (11). At frequency offsets below 2,000 Hz, Ulmer et al. (14) and Moran and Hamilton (22) have recently shown that spin lock relaxation phenomena sensitive to tissue T1/T2 ratios also contribute to MR signal characteristics during MT saturation.

Although the precise mechanisms underlying the MT phenomenon are incompletely understood, there is general agreement that the central effect of MT pulses is to reduce signal from tissues rich in macromolecules, particularly those containing relatively large numbers of hydrogen nuclei incorporated into cell membranes, phospholipids, enzymes, and proteins. We therefore reasoned that if the T1 shortening in the pituitary bright spot resulted from water interactions with membrane proteins or phospholipid vesicles, its MR signal should be easily suppressed by MT pulses.

The results of our MT experiment do not support a mechanism of T1 shortening based on water/phospholipid vesicle interactions. The MTR of the posterior lobe was only 10.8%, slightly lower than that of the anterior lobe (12.3%) and significantly lower than that of the brainstem (21.9%) or corpus callosal white matter (25.0%). If significant direct water/macromolecule, water/membrane, or water/phospholipid interactions were present in the neurohypophysis, we would expect appreciable suppression of its signal on the MT images. The fact that we observe so little MT suppression in the neurohypophysis suggests that an alternative relaxation mechanism should be considered. Possible candidates for T1 shortening consistent with our MT experiments include water interactions with paramagnetic substances or a low molecular weight molecule (e.g., vasopressin, neurophysins).

In summary, the high signal of the posterior pituitary gland suppresses only slightly on MT images, having a behavior similar to the anterior lobe but significantly different from the rest

of the brain. These findings suggest that direct water/macromolecule, water/membrane, or water/phospholipid interactions are not likely to be responsible for the appearance of the bright spot and that alternative mechanisms should be considered.

#### REFERENCES

1. Elster AD. Modern imaging of the pituitary. *Radiology* 1993;187:1-14.

2. Mark L, Pech P, Daniels D, Charles C, Williams A, Haughton V. Pituitary fossa: a correlative anatomic and MR study. *Radiology* 1984;153:453-7.

3. Nishimura K, Fujisawa I, Togashi K, et al. Posterior lobe of the pituitary: identification by lack of chemical shift artifact. *J Comput Assist Tomogr* 1986;10:899-902.

4. Fujisawa I, Asato R, Nishimura K, et al. Anterior and posterior lobes of the pituitary gland: assessment by 1.5 T MR imaging. *J Comput Assist Tomogr* 1987;11:214-20.

5. Kucharczyk J, Kucharczyk W, Berry I, et al. Histochemical characterization and functional significance of the hyperintense signal on MR images of the posterior pituitary. *AJNR* 1988;9:1079-83.

6. Fujisawa I, Asato R, Kawata M, et al. Hyperintense signal of the posterior pituitary on T1weighted MR images: an experimental study. *J Comput Assist Tomogr* 1989;13:371-7.

7. Kucharczyk W, Lenkinski RE, Kucharczyk J, Henkelman RM. The effect of phospholipid vesicles on the NMR relaxation of water: an explanation for the MR appearance of the neurohypophysis? *AJNR* 1990;11:693-700.

8. Fujisawa I, Nishimura K, Asato R, et al. Posterior lobe of the pituitary in diabetes insipidus: MR findings. *J Comput Assist Tomogr* 1987;11:221-5.

9. Columbo N, Berry I, Kucharczyk J, et al. Posterior pituitary gland: appearance on MR images in normal and pathologic states. *Radiology* 1987;165:481-5.

10. Wolff SD, Balaban RS. Magnetization transfer contrast (MTC) and tissue water proton relaxation in vivo. *Magn Res Med* 1989;10:135-44.

11. Elster AD, Mathews VP, King JC, Hamilton CA. Cranial tissues: appearance at gadoliniumenhanced and nonenhanced MR imaging with magnetization transfer contrast. *Radiology* 1994;190:541-6.

12. Koenig SH, Brown RD III, Ugolini R. Magnetization transfer in cross-linked bovine serum albumin solutions at 200 MHz: a model for tissue. *Magn Res Med* 1993;29:311-6.

13. Niemi PT, Komu MES, Koskinen SK. Tissue specificity of low-field-strength magnetization transfer contrast imaging. *J Magn Res Imag* 1992;2:197-201.

14. Ulmer JL, Mathews VP, Hamilton CA, Elster AD, Moran PR. Magnetization transfer or

spin-lock? An investigation of off-resonance saturation pulse imaging with varying frequency offsets. *AJNR* 1996;17:805-19.

15. Elster AD, Mathews VP, King JC, Hamilton CA. Improved detection of gadolinium enhancement using magnetization transfer imaging. *Neuroimag Clin North Am* 1994;4:185-92.

16. Forsén S, Hoffman RA. Study of moderately rapid chemical exchange reactions by means of nuclear magnetic double resonance. *J Chem Phys* 1963;39:2892-901.

17. Drayer BP. Balance between creativity and anatomic correlation in image interpretation. *Radiology* 1988;168:214.

18. Fujisawa I. Hyperintense signal on MR images of the pituitary gland [Letter]. *AJNR* 1991;12:581-2.

19. Mark LP, Haughton VM. The posterior sella bright spot: a perspective. *AJNR* 1990;11:701-2.

20. Schneider E, Prost RW, Glover GH. Pulsed magnetization transfer versus continuous wave irradiation for tissue contrast enhancement. *J Magn Res Imag* 1993;3:417-23.

21. Edzes HT, Samulski ET. Cross relaxation and spin diffusion in the proton NMR of hydrated collagen. *Nature* 1977;265:521-3.

22. Moran PR, Hamilton CA. Near-resonance spin-lock contrast. *Magn Res Imag* 1995;13:837-46.

Index Terms: Pituitary, anatomy; Hypophysis; Magnetization transfer imaging

### **Cited By:**

This article has been cited **15** time(s).

Journal of Veterinary Medical Science Relationship between arginine vasopressin and high signal intensity in the pituitary posterior lobe on T1-weighted MR images in dogs Teshima, T; Hara, Y; Masuda, H; Taoda, T; Nezu, Y; Harada, Y; Yogo, T; Hasegawa, D; Orima, H; Osamura, RY; Tagawa, M Journal of Veterinary Medical Science, 70(7): 693-699.

Biological Psychiatry Decreased pituitary volume in patients with bipolar disorder Sassi, RB; Nicoletti, M; Brambilla, P; Harenski, K; Mallinger, AG; Frank, E; Kupfer, DJ; Keshavan, MS; Soares, JC Biological Psychiatry, 50(4): 271-280.

Journal of Clinical Endocrinology & Metabolism

Effects of aging on vasopressin production in a kindred with autosomal dominant neurohypophyseal diabetes insipidus due to the Delta E47 neurophysin mutation Mahoney, CP; Weinberger, E; Bryant, C; Ito, M; Jameson, JL; Ito, M Journal of Clinical Endocrinology & Metabolism, 87(2): 870-876.

American Journal of Neuroradiology

MR imaging presentation or intracranial disease associated with Langerhans cell histiocytosis Prayer, D; Grois, N; Prosch, H; Gadner, H; Barkovich, AJ American Journal of Neuroradiology, 25(5): 880-891.

Neuroradiology Magnetic resonance imaging of the normal pituitary gland using ultrashort TE (UTE) pulse sequences (REV 1.0) Portman, O; Flemming, S; Cox, JPD; Johnston, DG; Bydder, GM Neuroradiology, 50(3): 213-220. 10.1007/s00234-007-0329-7 <u>CrossRef</u> Acta Radiologica High signal intensity of the posterior pituitary gland on T1-weighted MR images - Correlation with plasma vasopressin concentration to water deprivation Lee, MH; Choi, HY; Sung, YA; Lee, JK Acta Radiologica, 42(2): 129-134.

Endocrinology and Metabolism Clinics of North America Current approaches to imaging of the sellar region and pituitary Naidich, MJ; Russell, EJ Endocrinology and Metabolism Clinics of North America, 28(1): 45-+.

Neuroradiology Magnetisation transfer imaging of the normal adenohypophysis: the effect of sex and age Argyropoulou, MI; Kiortsis, DN; Metafratzi, Z; Efremidis, SC Neuroradiology, 43(4): 305-308.

Depression and Anxiety Normal pituitary volumes in children and adolescents with bipolar disorder: A magnetic resonance imaging study Chen, HH; Nicoletti, M; Sanches, M; Hatch, JP; Sassi, RB; Axelson, D; Brambilla, P; Keshavan, MS; Ryan, N; Birmaher, B; Soares, JC Depression and Anxiety, 20(4): 182-186. 10.1002/da.20044 <u>CrossRef</u> Clinical Endocrinology A signal peptide mutation of the arginine vasopressin gene in monozygotic twins Boson, WL; Sarubi, JC; d'Alva, CB; Friedman, E; Faria, D; De Marco, L; Wajchenberg, B Clinical Endocrinology, 58(1): 108-110.

Journal of Manipulative and Physiological Therapeutics The empty sella Atherton, WW; Kettner, NW Journal of Manipulative and Physiological Therapeutics, 22(7): 478-482.

Biological Psychiatry Pituitary volumes in pediatric maltreatment-related posttraumatic stress disorder Thomas, LA; De Bellis, MD Biological Psychiatry, 55(7): 752-758. 10.1016/j.biopsych.2003.11.021 <u>CrossRef</u> Radiology Posterior lobe of the pituitary gland: Correlation between signal intensity on T1-weighted MR images and vasopressin concentration Kurokawa, H; Fujisawa, I; Nakano, Y; Kimura, H; Akagi, K; Ikeda, K; Uokawa, K; Tanaka, Y Radiology, 207(1): 79-83.

Canadian Journal of Neurological Sciences Distortion of normal pituitary structures in sellar pathologies on MRI Sade, B; Mohr, G; Vezina, JL Canadian Journal of Neurological Sciences, 31(4): 467-473.

International Journal of Molecular Medicine Familial neurohypophyseal diabetes insipidus associated with a novel mutation in the vasopressin-neurophysin II gene Fujii, H; Iida, S; Moriwaki, K International Journal of Molecular Medicine, 5(3): 229-234.

© Lippincott-Raven Publishers